

Wound Repair

James R. Hupp



CHAPTER



CHAPTER OUTLINE

WOUND REPAIR

Cause of Tissue Damage

Epithelialization

Stages of Wound Healing

Inflammatory Stage

Fibroplastic Stage

Remodeling Stage

SURGICAL SIGNIFICANCE OF WOUND HEALING

CONCEPTS

Factors that Impair Wound Healing

Foreign Material

Necrotic Tissue

Ischemia

Tension

Healing by Primary and Secondary Intention

Healing of Extraction Sockets

Bone Healing

Implant Osseointegration

Facial Neuropathology of Traumatic Origin

Classification

Nerve Healing

An important aspect of any surgical procedure is the preparation of the wound for healing. It is therefore mandatory that individuals intending to perform surgery possess a thorough understanding of the biology of normal tissue repair processes.

Tissue injury can be caused by either pathologic conditions or by traumatic events. The dental surgeon has some control over pathologic tissue damage such as the likelihood of a wound infection. However, the surgeon can favorably or unfavorably alter the amount and severity of traumatically induced tissue injury and therefore can contribute to promoting or impeding wound healing.

This chapter discusses the ways in which perioperative tissue injury occurs and the events normally present during the healing of soft and hard tissues.

WOUND REPAIR

Cause of Tissue Damage

Traumatic injuries can be caused by physical or chemical insults (Box 4-1). Physical means of producing tissue damage include incision or crushing, extremes of temperature or irradiation, desiccation, and obstruction of arterial inflow or venous outflow. Chemicals able to cause injury include those with unphysiologic pH or tonicity, those that disrupt protein integrity, and those that cause ischemia by producing vascular constriction or thrombosis.

Epithelialization

Injured epithelium has a genetically programmed regenerative ability that allows it to reestablish its integrity

BOX 4-1

Causes of Tissue Damage

Physical

- Incision
- Crushing
- Overheating
- Overcooling
- Desiccation
- Irradiation
- Compromised blood flow

Chemical

- Agents with unphysiologic pH
- Agents with unphysiologic tonicity
- Proteases
- Vasoconstrictors
- Thrombogenic agents

through proliferation, migration, and a process known as *contact inhibition*. In general, a free edge of epithelium continues to migrate (by proliferation of germinal epithelial cells that advance the free edge forward) until it comes into contact with another free edge of epithelium, where it is signaled to stop growing laterally.

Although it is theorized that chemical mediators (released from epithelial cells that have lost contact with other epithelial cells circumferentially) regulate this process, no definitive evidence for this is yet available. Wounds in which only the surface epithelium is injured (i.e., abrasions) heal by proliferation of epithelium across the wound bed from the epithelium contained in rete pegs and adnexal tissues. Because epithelium does not normally contain blood vessels, the epithelium in wounds in which the subepithelial tissue is also damaged proliferates across whatever vascularized tissue bed is available and stays under the portion of the superficial blood clot that desiccates (i.e., forms a scab) until it reaches another epithelial margin. Once the wound is fully epithelialized, the scab loosens and is dislodged.

An example of the rarely detrimental effect of the process of contact inhibition controlling epithelialization occurs when an opening is accidentally made into a maxillary sinus during tooth extraction. If the epithelium of both the sinus wall and the oral mucosa is injured, it begins to proliferate in both areas. In this case the first free epithelial edge the sinus epithelium may contact is oral mucosa, thereby creating an oroantral fistula (i.e., an epithelialized tract between the oral cavity and the maxillary sinus).

The process of reepithelialization (i.e., secondary epithelialization) is sometimes used therapeutically by oral and maxillofacial surgeons during certain preprosthetic surgical procedures in which an area of oral mucosa is denuded of epithelium (i.e., unattached gingiva) and then left to epithelialize by adjacent epithelium (i.e., attached gingiva) creeping over the wound bed.

Stages of Wound Healing

Regardless of the cause of nonepithelial tissue injury, a stereotypic process is initiated that, if able to proceed unimpeded, works to restore tissue integrity. This process is called wound healing. The process has been divided

into basic stages that, although not mutually exclusive, take place in this sequence. These three basic stages are (1) inflammatory, (2) fibroplastic, and (3) remodeling.

Inflammatory stage. The inflammatory stage begins the moment tissue injury occurs and, in the absence of factors that prolong inflammation, lasts 3 to 5 days. It has two phases: vascular and cellular. The vascular events set in motion during inflammation begin with an initial vasoconstriction of disrupted vessels as a result of normal vascular tone. The vasoconstriction slows blood flow into the area of injury, promoting blood coagulation. Within minutes, histamine and prostaglandins E₁ and E₂, elaborated by white blood cells, cause vasodilation and open small spaces between endothelial cells, which allows plasma to leak and leukocytes to migrate into interstitial tissues. Fibrin from the transudated plasma causes lymphatic obstruction, and the transudated plasma—aided by obstructed lymphatics—accumulates in the area of injury, functioning to dilute contaminants. This fluid collection is called edema (Fig. 4-1).

The cardinal signs of inflammation are redness (i.e., erythema) and swelling (i.e., edema), with warmth and pain—*rubor et tumor cum calore et dolore* (Celsus, 30 BC to 38 AD) and loss of function—*functio laesa* (Virchow, 1821 to 1902). Warmth and erythema are caused by vasodilation; swelling is caused by transudation of fluid; and pain and loss of function are caused by histamine, kinins, and prostaglandins released by leukocytes, as well as by pressure from edema.

The cellular phase of inflammation is triggered by the activation of serum complement by tissue trauma. Complement-split products, particularly C3a and C5a, act as chemotactic factors and cause polymorphonuclear leukocytes (neutrophils) to stick to the side of blood vessels (margination) and then migrate through the vessel walls (diapedesis). Once in contact with foreign materials (e.g., bacteria), the neutrophils release the contents of their lysosomes (degranulation). The lysosomal enzymes (consisting primarily of proteases) work to destroy bacteria and other foreign materials and to digest necrotic tissue. Clearance of debris is also aided by monocytes, such as macrophages, which phagocytize foreign and necrotic materials. With time, lymphocytes accumulate at the site of tissue injury. The lymphocytes are in the B or T groups: B lymphocytes are able to recognize antigenic material, produce antibodies that assist the remainder of the immune system in identifying foreign materials, and interact with complement to lyse foreign cells. T lymphocytes are divided into three principal subgroups: (1) helper T cells, which stimulate B cell proliferation and differentiation; (2) suppressor T cells, which work to regulate the function of helper T cells; and (3) cytotoxic (killer) T cells, which lyse cells bearing foreign antigens.

The inflammatory stage is sometimes referred to as the *lag phase*, because this is the period during which no significant gain in wound strength occurs (because little collagen deposition is taking place). The principal material holding a wound together during the inflammatory stage is fibrin, which possesses little tensile strength (Fig. 4-2).

Fibroplastic stage. The strands of fibrin, which are derived from the blood coagulation, crisscross wounds to

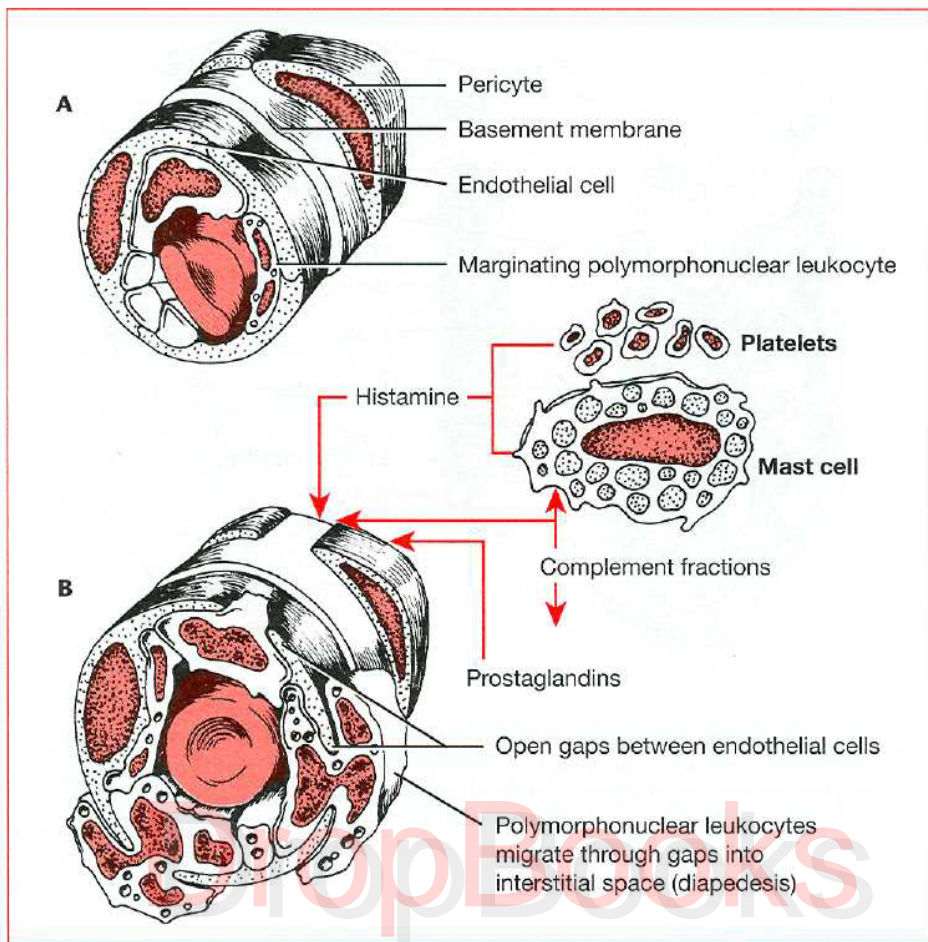

FIG. 4-1 Early vascular responses to injury. Initial transient vasoconstriction (A) is soon followed by vasodilation (B). Vasodilation is caused by the actions of histamine, prostaglandins, and other vasodilatory substances. Dilation causes intercellular gaps to occur, which allows egress of plasma and emigration of leukocytes. (Copyright 1977 and 1981. Icon Learning Systems. Reprinted with permission from the *Clinical Symposia*, vol. 29/3 illustrated by John A. Craig, MD, and vol. 22/2 illustrated by Frank H. Netter, MD. All rights reserved.)

form a latticework on which fibroblasts can begin laying down ground substance and tropocollagen. This is the fibroplastic stage of wound repair. The ground substance consists of several mucopolysaccharides, which act to cement collagen fibers together. The fibroblasts transform local and circulating pluripotential mesenchymal cells that begin tropocollagen production on the third or fourth day after tissue injury. Fibroblasts also secrete fibronectin, a protein that performs several functions. Fibronectin helps stabilize fibrin, assists in recognizing foreign material that should be removed by the immune system, acts as a chemotactic factor for fibroblasts, and helps to guide macrophages along fibrin strands for eventual phagocytosis of fibrin by macrophages.

The fibrin network is also used by new capillaries, which bud from existing vessels along the margins of the wound and run along fibrin strands to cross the wound. As fibroplasia continues, with increasing ingrowth of new cells, fibrinolysis occurs, which is caused by plasmin brought in by the new capillaries to remove the fibrin strands that have become unnecessary (Fig. 4-3).

Fibroblasts deposit tropocollagen, which undergoes cross-linking to produce collagen. Initially collagen is produced in excessive amounts and is laid down in a haphazard manner. The poor orientation of fibers decreases the effectiveness of a given amount of collagen to produce wound strength, so an overabundance of collagen is necessary to strengthen the healing wound initially. Despite the poor organization of collagen, wound strength rapidly increases during the fibroplastic stage, which normally lasts 2 to 3 weeks. If a wound is placed under tension at the beginning of fibroplasia, it tends to pull apart along the initial line of injury. However, if the wound were to be placed under tension near the end of fibroplasia, it would open along the junction between old collagen previously on the edges of the wound and newly deposited collagen. Clinically, the wound at the end of the fibroplastic stage will be stiff because of the excessive amount of collagen, erythematous because of the high degree of vascularization, and able to withstand 70% to 80% as much tension as uninjured tissue (Fig. 4-4).

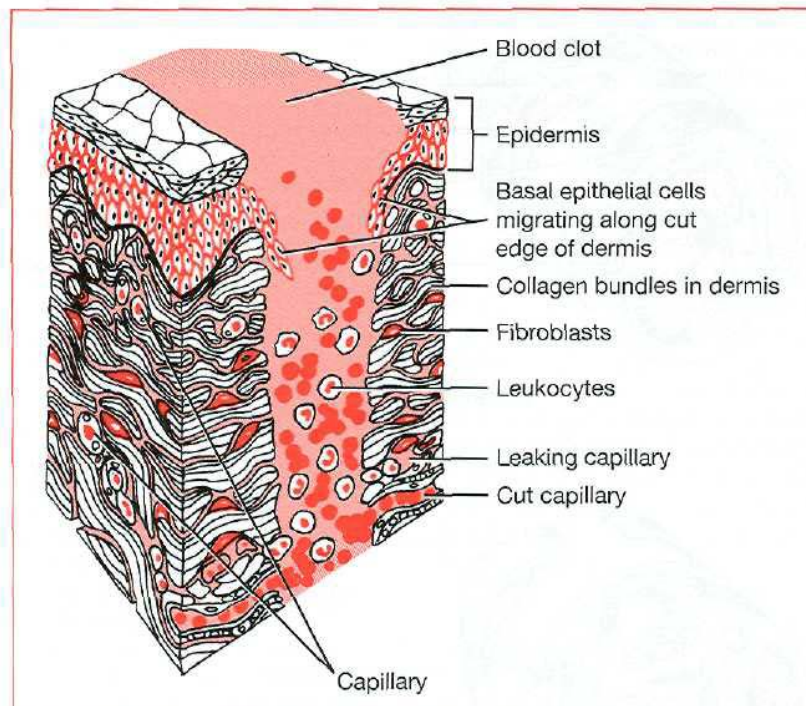

FIG. 4-2 Inflammatory (lag) stage of wound repair. Wound fills with clotted blood, inflammatory cells, and plasma. Adjacent epithelium begins to migrate into wound, and undifferentiated mesenchymal cells begin to transform into fibroblasts. (Copyright 1977 and 1981. Icon Learning Systems. Reprinted with permission from the *Clinical Symposia*, vol. 29/3 illustrated by John A. Craig, MD, and vol 22/2 illustrated by Frank H. Netter, MD. All rights reserved.)

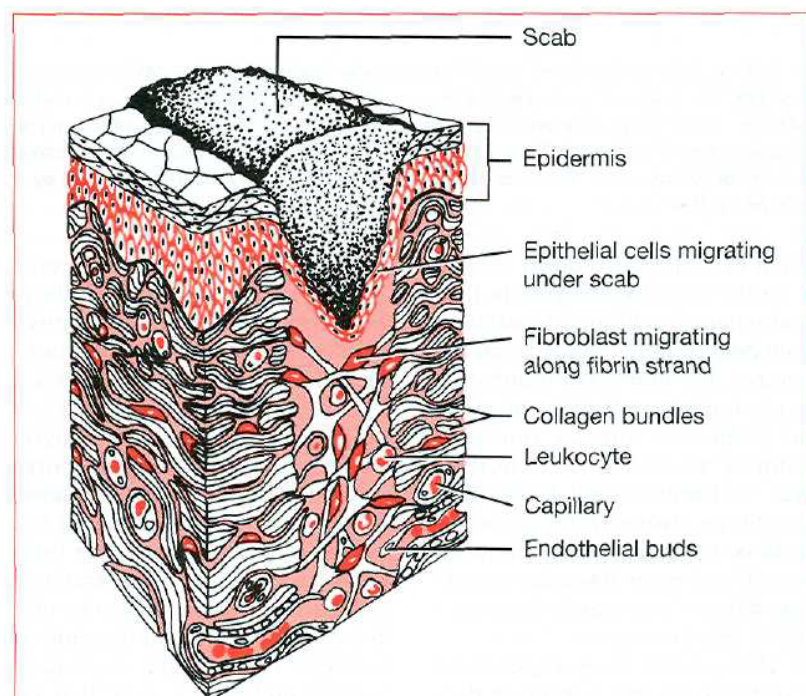

FIG. 4-3 Migratory phase of fibroplastic stage of wound repair. Continued epithelial migration occurs, leukocytes dispose of foreign and necrotic materials, capillary ingrowth begins, and fibroblasts migrate into wound along fibrin strands. (Copyright 1977 and 1981. Icon Learning Systems. Reprinted with permission from the *Clinical Symposia*, vol. 29/3 illustrated by John A. Craig, MD, and vol 22/2 illustrated by Frank H. Netter, MD. All rights reserved.)

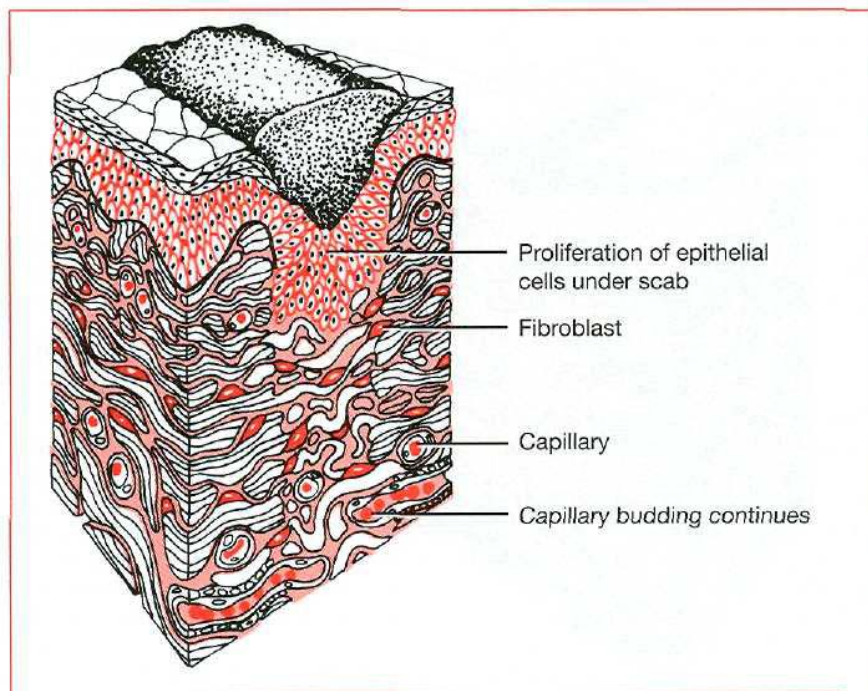

FIG. 4-4 Proliferate phase of fibroplastic stage of wound repair. Proliferation increases epithelial thickness, collagen fibers are haphazardly laid down by fibroblasts, and budding capillaries begin to establish contact with their counterparts from other sites in wound. (Copyright 1977 and 1981. Icon Learning Systems. Reprinted with permission from the *Clinical Symposia*, vol. 29/3 illustrated by John A. Craig, MD, and vol 22/2 illustrated by Frank H. Netter, MD. All rights reserved.)

Remodeling stage. The final stage of wound repair, which continues indefinitely, is known as the *remodeling stage*, although some use the term *wound maturation*. During this stage many of the previous randomly laid collagen fibers are destroyed as they are replaced by new collagen fibers, which are oriented to better resist tensile forces on the wound. In addition, wound strength increases slowly but not with the same magnitude of increase seen during the fibroplastic stage. Wound strength never reaches more than 80% to 85% of the strength of uninjured tissue. Because of the collagen fibers' more efficient orientation, fewer of them are necessary; the excess is removed, which allows the scar to soften. As wound metabolism lessens, vascularity is decreased, which diminishes wound erythema. Elastin found in normal skin and ligaments is not replaced during wound healing, so injuries in those tissues cause a loss of flexibility along the scarred area (Fig. 4-5).

A final process, which begins near the end of fibroplasia and continues during the early portion of remodeling, is wound contraction. In most cases wound contraction plays a beneficial role in wound repair, although the exact mechanism that contracts a wound is still unclear. During wound contraction the edges of a wound migrate toward each other. In a wound in which the edges are not or will not be placed in apposition, wound contraction diminishes the size of the wound. However, contraction can cause problems, such as those seen in victims of third-degree (full-thickness) burns of skin, who develop deforming and debilitating contractures if wounds are not covered with

skin grafts and aggressive physical therapy is not performed. Another example of detrimental contraction is seen in individuals suffering sharply curved lacerations, who frequently are left with a mound of tissue on the concave side of the scar because of wound contraction, even when the edges are well readapted. Contraction can be lessened by placement of a layer of epithelium between the free edges of a wound. Surgeons use this phenomenon when they place skin grafts on the bared periosteum during a vestibuloplasty or on full-thickness burn wounds.

SURGICAL SIGNIFICANCE OF WOUND HEALING CONCEPTS

The surgeon can create conditions that either augment or impede the natural wound repair process. Adherence to surgical principles (see Chapter 3) facilitates optimal wound healing, with reestablishment of tissue continuity, minimization of scar size, and restoration of function. It should be remembered that no wound in skin, oral mucosa, or muscle heals without scar formation. The surgeon's goal with respect to scar formation is not to prevent a scar, but rather to produce a scar that minimizes loss of function and looks as inconspicuous as possible.

Factors that Impair Wound Healing

Four factors can impair wound healing in an otherwise healthy individual: (1) foreign material, (2) necrotic tissue, (3) ischemia, and (4) wound tension.

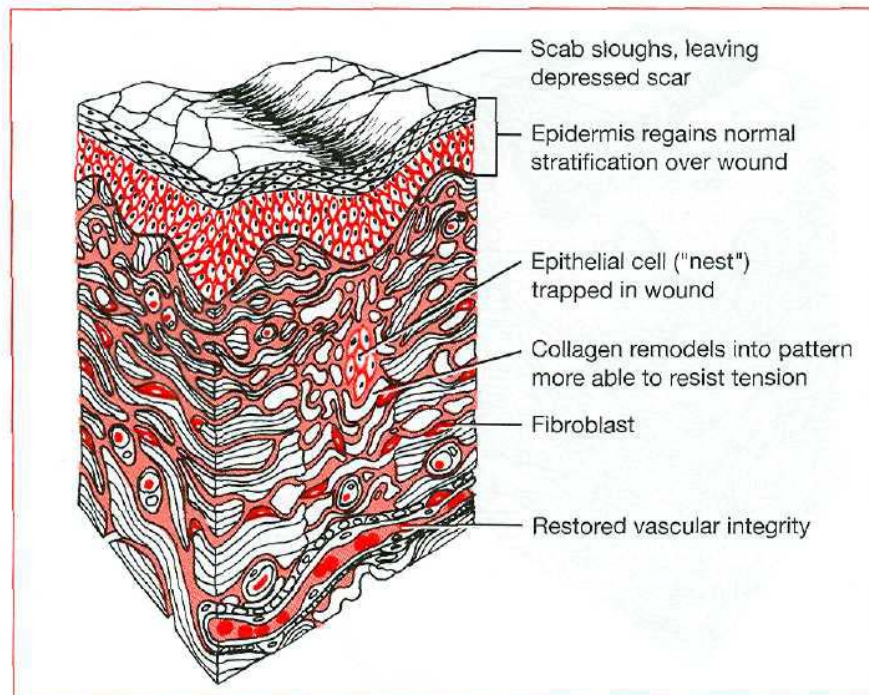

FIG. 4-5 Remodeling stage of wound repair. Epithelial stratification is restored, collagen is remodeled into more efficiently organized patterns, fibroblasts slowly disappear, and vascular integrity is reestablished. (Copyright 1977 and 1981. icon Learning Systems. Reprinted with permission from the *Clinical Symposia*, vol. 29/3 illustrated by John A. Craig, MD, and vol 22/2 illustrated by Frank H. Netter, MD. All rights reserved.)

Foreign material. Foreign material is everything the host organism's immune system views as "nonself," including bacteria, dirt, suture material, and so on. Foreign materials cause three basic problems. First, bacteria can proliferate and cause an infection in which bacterial proteins that destroy host tissue are released. Second, nonbacterial foreign material acts as a haven for bacteria by sheltering them from host defenses and thus promoting infection. Third, foreign material is often antigenic and can stimulate a chronic inflammatory reaction that decreases fibroplasia.

Necrotic tissue. Necrotic tissue in a wound causes two problems. The first is that its presence serves as a barrier to the ingrowth of reparative cells. The inflammatory stage is then prolonged while white blood cells remove the necrotic debris through the processes of enzymatic lysis and phagocytosis. The second problem is that, similar to foreign material, necrotic tissue serves as a protected niche for bacteria. Necrotic tissue frequently includes blood that collects in a wound (hematoma), where it can serve as an excellent nutrient source for bacteria.

Ischemia. Decreased blood supply to a wound interferes with wound repair in several ways. It can lead to further tissue necrosis and also lessen the delivery to a wound of antibodies, white blood cells, and antibiotics, which thereby increases the chances of wound infection. Wound ischemia decreases the delivery of oxygen and the nutrients necessary for proper healing. Ischemia can be caused by several things, including tight or incorrectly located sutures, improperly designed flaps, excessive

external pressure on a wound, internal pressure on a wound (seen, for example, with hematomas), systemic hypotension, peripheral vascular disease, and anemia.

Tension. Tension on a wound is the final factor that can impede wound healing. Tension in this case is anything tending to hold wound edges apart. If sutures are used to overcome excessive wound tension, the tissue encompassed by the sutures will be strangulated, producing ischemia. If sutures are removed too early in the healing process, the wound under tension will probably reopen and then heal with excessive scar formation and wound contraction. If sutures are left in too long in an attempt to overcome wound tension, the wound will still tend to spread open during the remodeling stage of healing, and the tract into the epithelium through which the sutures ran will epithelialize and leave a permanent disfiguring mark.

Healing by Primary and Secondary Intention

Clinicians use the terms *primary intention* and *secondary intention* to describe the two basic methods of wound healing. In healing by primary intention, the edges of a wound in which there is no tissue loss are placed and stabilized in essentially the same anatomic position they held before injury and are allowed to heal. Wound repair then occurs with minimal scar tissue, because the tissues would not "perceive" that an injury had occurred. Strictly speaking, healing by primary intention is only a theoretic ideal, impossible to attain clinically; however, the

term is generally used to designate wounds in which the edges are closely reapproximated. This method of wound repair lessens the amount of reepithelialization, collagen deposition, contraction, and remodeling necessary during healing. Therefore healing occurs more rapidly, with a lower risk of infection and with less scar formation than in wounds allowed to heal by secondary intention. Examples of wounds that heal by primary intention include well-repaired lacerations or incisions, well-reduced bone fractures, and anatomic nerve reanastomoses of recently severed nerves. In contrast, healing by secondary intention implies that a gap is left between the edges of an incision or laceration or between bone or nerve ends after repair, or it implies that tissue loss has occurred in a wound that prevents close approximation of wound edges. These situations require a large amount of epithelial migration, collagen deposition, contraction, and remodeling during healing. Healing is slower and produces more scar tissue than is the case with healing by primary intention. Examples of wounds allowed to heal by secondary intention include extraction sockets, poorly reduced fractures, deep ulcers, and large avulsive injuries of any soft tissue.

Some surgeons use the term *tertiary intention* to refer to the healing of wounds through the use of tissue grafts in large wounds healing by secondary intention.

Healing of Extraction Sockets

The removal of a tooth initiates the same sequence of inflammation, epithelialization, fibroplasia, and remodeling seen in prototypic skin or mucosal wounds. As previously mentioned, sockets heal by secondary intention, and many months must pass before a socket heals to the degree to which it becomes difficult to distinguish from the surrounding bone when viewed radiographically.

When a tooth is removed, the remaining empty socket consists of cortical bone (the radiographic lamina dura) covered by torn periodontal ligaments, with a rim of oral epithelium (gingiva) left at the coronal portion. The socket fills with blood, which coagulates and seals the socket from the oral environment.

The inflammatory stage occurs during the first week of healing. White blood cells enter the socket to remove contaminating bacteria from the area and begin to break down any debris, such as bone fragments, that are left in the socket. Fibroplasia also begins during the first week, with the ingrowth of fibroblasts and capillaries. The epithelium migrates down the socket wall until it either reaches a level at which it contacts epithelium from the other side of the socket or it encounters the bed of granulation tissue (i.e., tissue filled with numerous immature capillaries and fibroblasts) under the blood clot over which it can migrate. Finally, during the first week of healing, osteoclasts accumulate along the crestal bone.

The second week is marked by the large amount of granulation tissue that fills the socket. Osteoid deposition has begun along the alveolar bone lining the socket. In smaller sockets the epithelium may have become fully intact by this point.

The processes begun during the second week continue during the third and fourth weeks of healing, with

epithelialization of most sockets complete at this time. The cortical bone continues to be resorbed from the crest and walls of the socket, and new trabecular bone is laid down across the socket. It is not until 4 to 6 months after extraction that the cortical bone lining a socket is fully resorbed; this is recognized radiographically by a loss of a distinct lamina dura. As bone fills the socket, the epithelium moves toward the crest and eventually becomes level with adjacent crestal gingiva. The only visible remnant of the socket after 1 year is the rim of fibrous (scar) tissue that remains on the edentulous alveolar ridge.

Bone Healing

The events that occur during normal wound healing of soft-tissue injuries (e.g., inflammation, fibroplasia, remodeling) also take place during the repair of an injured bone. However, in contrast to soft tissues, osteoblasts and osteoclasts are also involved to reconstitute and remodel the damaged ossified tissue.

Osteogenic cells (osteoblasts) important to bone healing are derived from the following three sources: (1) periosteum, (2) endosteum, and (3) circulating pluripotential mesenchymal cells. Osteoclasts, derived from monocyte precursor cells, function to resorb necrotic bone and bone that needs to be remodeled. Osteoblasts then lay down osteoid, which, if immobile during healing, usually goes on to calcify.

The terms primary and secondary intention are appropriate for descriptions of bone repair. If a bone is fractured* and the free ends of the bone are more than 1 mm or so apart, the bone heals by secondary intention; that is, during the fibroplastic stage of healing a large amount of collagen must be laid down to bridge the bony gap (Fig. 4-6). The fibroblasts and osteoblasts actually produce so much fibrous matrix that the healing tissue extends circumferentially beyond the free ends of the bone and forms what is called a *callus* (Fig. 4-7). Under normal conditions the fibrous tissue, including the callus, ossifies. During the remodeling stage, bone that was haphazardly produced is resorbed by osteoclasts, and osteoblasts lay down new bone directed to resist low-grade tensions placed on the bone (Fig. 4-8).

Healing of bone by primary intention occurs when the bone is either incompletely fractured so that the fractured ends do not become separated from each other (greenstick fracture), or when a surgeon closely reapproximates and rigidly stabilizes the fractured ends of a bone (anatomic reduction of the fracture). In both of these situations, little fibrous tissue is produced and reossification of the tissue within the fracture area occurs quickly, with minimal callus formation. The surgical technique that comes closest to allowing bone to heal by primary intention is anatomic reduction of the application of bone plates that rigidly hold the ends of the bone together. This minimizes the distance between the ends of a fractured bone so that ossification across the fracture gap can occur with little intervening fibrous tissue formation.

*The term *fracture* used with respect to bone repair includes not only **traumatic** injured bone but also bone cuts purposely made by a surgeon during reconstructive surgery.

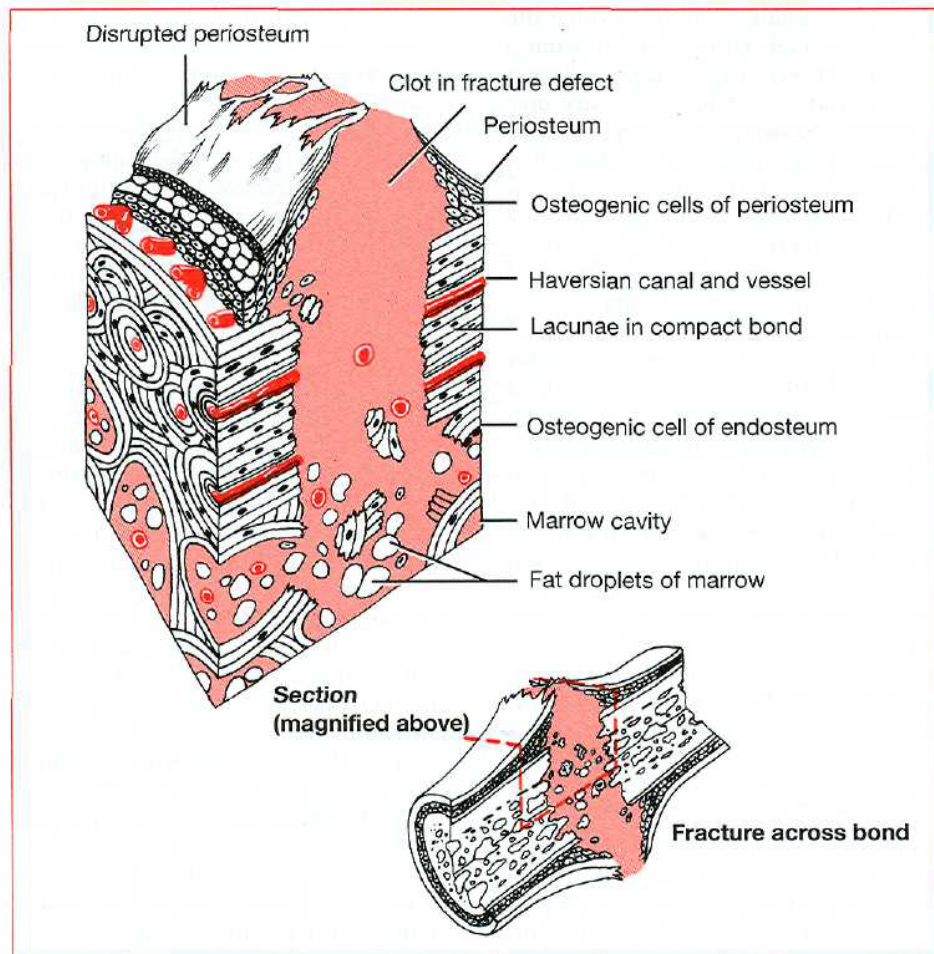

FIG. 4-6 Early phase of fibroplastic stage of bone repair. Osteogenic cells from periosteum and marrow proliferate and differentiate into osteoblasts, osteodasts, and chondroblasts, and capillary budding begins. (Copyright 1977 and 1981. Icon Learning Systems. Reprinted with permission from the *Clinical Symposia*, vol. 29/3 illustrated by John A. Craig, MD, and vol. 22/2 illustrated by Frank H. Netter, MD. All rights reserved.)

Two factors are important to proper bone healing: (1) vascularity and (2) immobility. The fibrous connective tissue that forms in a bony fracture site requires a high degree of vascularity (which carries blood with a normal oxygen content) for eventual ossification. If vascularity or oxygen supplies are sufficiently compromised, cartilage forms instead of bone. Furthermore, if vascularity or oxygen supplies are poor, the fibrous tissue does not chondrify or ossify.

Placing bone under continuous or repeated cycles of some tension stimulates continued osteoblastic bone formation. Bone is formed perpendicular to lines of tension to help withstand the forces placed on it. This is the basis of the functional-matrix concept of bone remodeling. However, excessive tension or torque placed on a healing fracture site produces mobility at the site. This mobility compromises vascularity of the wound and favors the formation of cartilage or fibrous tissue rather than bone along the fracture line; in a contaminated fracture it promotes wound infection (see Fig. 4-8).

Implant Osseointegration

The discovery of osseointegration in the 1960s forced a reexamination of traditional concepts of wound healing. Before acceptance of these findings it was thought that the body would eventually expel any foreign material placed through an epithelial surface. This would occur as the epithelium bordering the foreign material migrated down along the interface with the foreign material, finally fully surrounding the portion of the foreign body protruding into the body, causing the material to be completely external to the epithelial barrier. For a dental implant, this meant eventual loosening of the implant.

The innate tendency of nonmalignant epithelium to surround and externalize foreign material was thought to be the result of the principle of contact inhibition (discussed previously), whereby any epithelial surface disrupted by any force or object triggers epithelial growth and migration. The epithelium continues to spread until it contacts other epithelial cells and is inhibited.

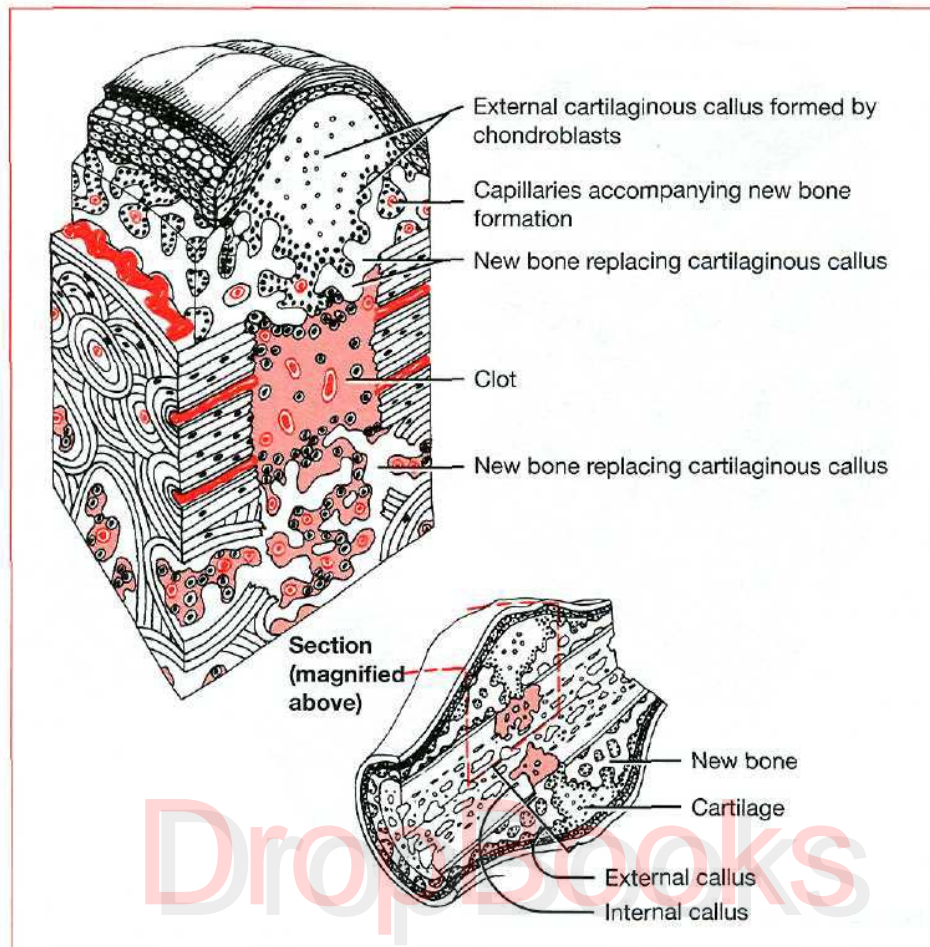

FIG. 4-7 Late phase of fibroplastic stage of bone repair. Osteoclasts resorb necrotic bone. In areas of sufficient oxygen tension, osteoblasts lay down new bone; in areas of low oxygen tension, chondroblasts lay down cartilage. In addition, capillary ingrowth continues and internal and external calluses form. (Copyright 1977 and 1981, Icon Learning Systems. Reprinted with permission from the *Clinical Symposia*, vol. 29/3 illustrated by John A. Craig, MD, and vol 22/2 illustrated by Frank H. Netter, MD. All rights reserved.)

ited from further lateral growth. Investigators found that if an inert foreign material was placed through an epithelial barrier and allowed to develop a biologic bond with surrounding bone, epithelial migration down into the bone along the implant surface would be resisted. However, if instead, the implant had an intervening layer of connective tissue between itself and the bone, epithelium would migrate down the implant, externalizing it. Thus when an implant integrated with bone (osseointegration), lateral growth of epithelium stopped without contact inhibition, as it was classically conceived to function (Fig. 4-9).

The reasons why epithelium does not continue to migrate when it meets a bone and implant interface are still unclear. Nonetheless, dentistry has used this aberration in normal wound healing principles to provide integrated metal posts (implants) that are extremely useful to stabilize dental prostheses. Surgeons use similar techniques to place implants through skin in other body sites to stabilize prosthetic ears, eyes, noses, and so on.

Wound healing around dental implants involves the two basic factors: (1) healing of bone to the implant and (2) healing of alveolar soft tissue to the implant. Dental implants made of pure titanium are used in the discussion of healing around dental implants; similar healing occurs around properly placed implants made of other inert materials.

Bone healing onto the surface of an implant must occur before any soft tissue forms between the bone and implant surfaces. Maximizing the likelihood of bone winning this race with soft tissue to cover the implant requires the following four factors: (1) a short distance between the bone and implant, (2) viable bone at or very near the surface of the bone along the implant, (3) no movement of the implant while bone is attaching to its surface, and (4) an implant surface free of contamination by organic or inorganic materials.

A short distance between the bone and implant depends on preparing a bony site into which the implant fits precisely. Minimizing bone damage during site prepa-

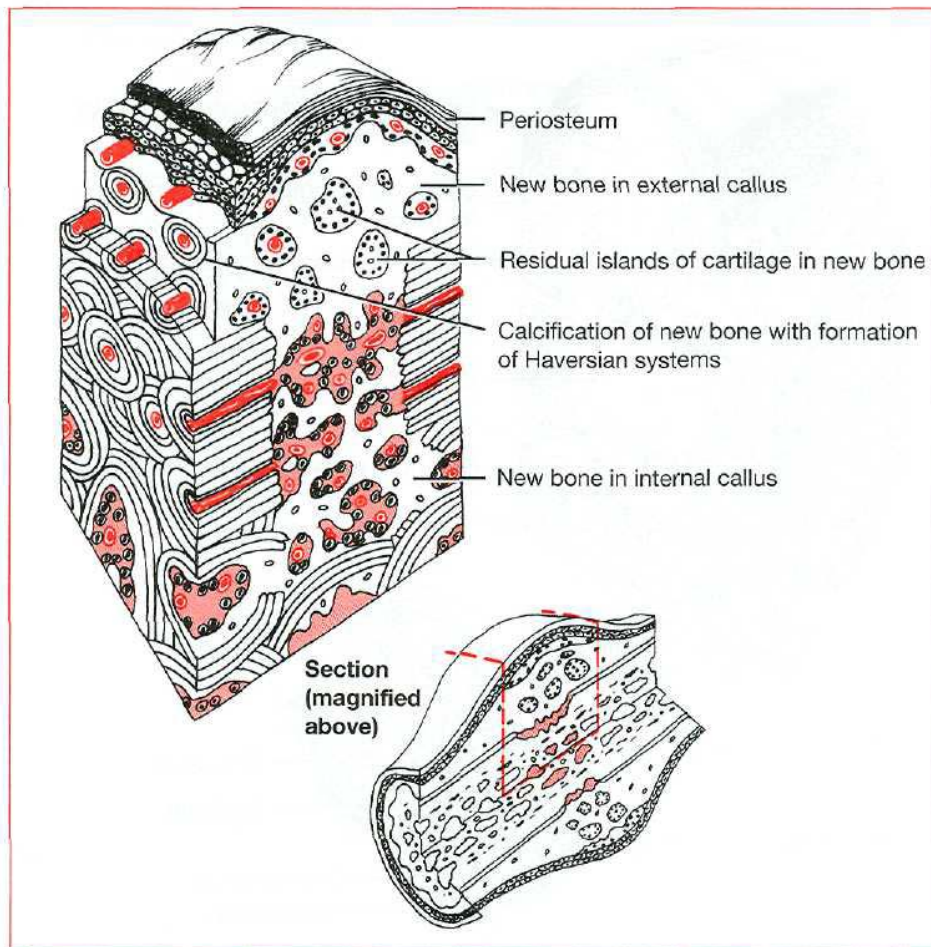

FIG. 4-8 Remodeling stage of bone repair. Osteoclasts remove unnecessary bone, and osteoblasts lay new bone tissue in response to stresses placed on bone. New haversian systems develop as concentric layers of cortical bone are deposited along blood vessels. Calluses gradually decrease in size. (Copyright 7 977 and 1981. Icon Learning Systems. Reprinted with permission from the *Clinical Symposia*, vol. 29/3 illustrated by John A. Craig, MD, and vol 22/2 illustrated by Frank H. Netter, MD. All rights reserved.)

ration preserves the viability of bone near the implant surface. Much of the damage caused by preparing an implant site is the result of heat from friction during the cutting process.

Limiting heat production and rapidly dissipating the heat created at the site help protect the viability of bone along the cut surface. This is accomplished by using sharp bone-cutting instruments and limited cutting speeds to minimize frictional heat and by keeping the bone cool with irrigation during site preparation. Additional damage to the cut surface of bone may occur if the site becomes infected. This is addressed to some degree by using aseptic surgical techniques, systemic topical antibiotics, or both.

Keeping forces off the implant prevents movement along the healing bone and implant interface during the critical portion of the healing period. Countersinking implants and using low-profile healing screws decrease the ability of any forces to be delivered to the implant.

Covering the top of the implant with gingiva during healing further protects it. Implants that are threaded or otherwise fit tightly into the prepared site are better protected from movement than nonthreaded or loose implants. Eventually, once initial integration has occurred, some limited daily pressure on the implant (1000 μ m of strain) will actually hasten cortical bone deposition on the implant surface.

Finally, the surface to which bone is intended to attach must be free of surface contaminants. Such contaminants include bacteria, oil, glove powder, foreign metals, and foreign proteins. The surface of an implant intended to osseointegrate must not be handled with bare or gloved fingers or forceps made of a metal different from the implant, or have retained machine oil or detergent.

The surface of pure titanium implants is completely covered by a 2000-Å-thick layer of titanium oxide. This stabilizes the surface, and it is to this oxidized surface that bone must attach for osseointegration to occur.

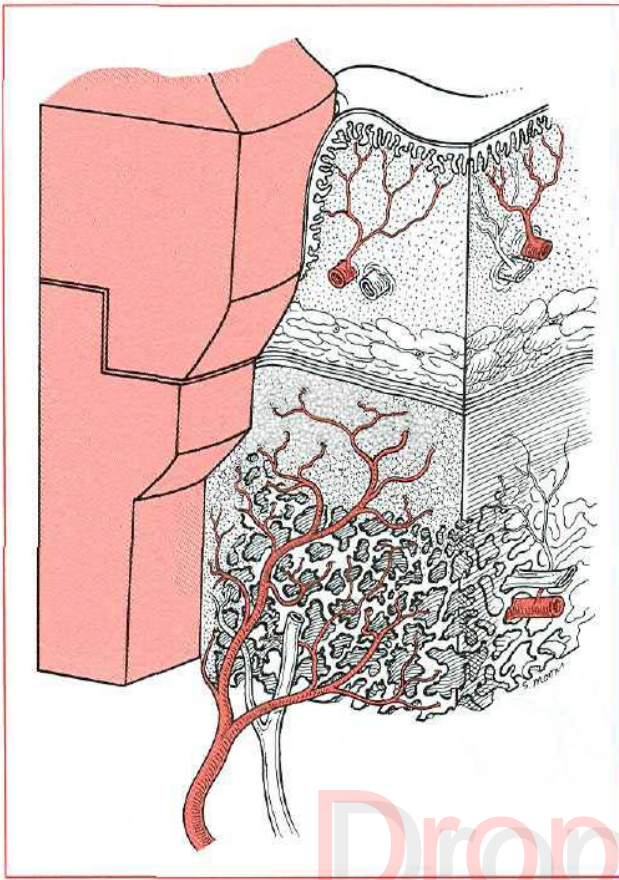

FIG. 4-9 Osseointegrated implant with direct bone and implant contact. Surface epithelium migration along implant halted by the direct bone and implant integration.

Regardless of how much care is taken to minimize damage to bone during implant site preparation, a superficial layer of bone along the surface of a prepared implant site becomes nonviable as a result of thermal and vascular trauma. Although the living cells in the bone die, the inorganic bone structure remains. Under the influence of local growth factors, bone cells directly underlying this bone structure and blood-borne undifferentiated mesenchymal cells repopulate and remodel the bony scaffold with osteoblasts, osteoclasts, and osteocytes. The nonviable bone is slowly replaced with new, viable cortical bone through the process of creeping substitution. Cutting cones move through the bone at a rate of 40 $\mu\text{m}/\text{day}$, removing dead bone and leaving new osteoid.

At the implant surface, glycosaminoglycans secreted by osteocytes coat the oxide layer. Soon osteoblasts begin to secrete a layer of osteoid over the proteoglycan layer. Bone then goes on to form if proper conditions (e.g., no implant movement, good oxygen supply) continue during the months required for healing. The greater the amount of available implant surface, the greater the amount of implant osseointegration. Thus longer or

wider-diameter implants and those with sandblasted rather than polished surfaces have more surface available for osseointegration.

The initial deposition of bone must occur before epithelium migrates onto or fibrous connective tissue forms on the implant surface. If soft tissue arrives first at any part of the implant surface, bone will never replace the soft tissue at that site. If too much of the implant surface becomes covered with soft tissue rather than bone, the implant will not become sufficiently osseointegrated to use for a dental prosthesis.

Clinicians have found that in some circumstances they can selectively aid the bone-forming process in its race to cover a surface before soft tissue fills the site. An example of this is the use of woven membranes that have a pore size adequate to allow oxygen and other nutrients to reach the bone grown beneath the membrane, while keeping fibroblasts and other tissue elements outside the membrane. By selectively excluding soft tissues, bone is "guided" into a desired position; thus *guided-tissue regeneration* is the term used to describe this process.

The component of an implant that extends through the oral mucosa also has the ability to alter the contact-inhibition process that normally controls closure of openings through epithelium. In this case once oral epithelium reaches the surface of a titanium abutment, it seems to stop migrating and secretes a ground substance that attaches the soft tissue to the metal. A hemidesmosomal, basal lamina system forms, further strengthening soft tissue attaching to the implant abutment.

Facial Neuropathology of Traumatic Origin

Injuries to sensory nerves of the maxillofacial region occasionally occur as the result of facial fractures, during the treatment of oral pathologic conditions, or when maxillofacial reconstructive surgery is performed. Fortunately most injured nerves spontaneously recover. However, in the past little was done to treat persistent sensory nerve disorders. Recent advances in the understanding of how nerves heal and in the surgical means of repairing peripheral nerves provide patients with the possibility of regaining normal nerve function.

The three branches of the **trigeminal** nerve injured most commonly, for which the altered sensation is clinically significant, are (1) the inferior alveolar-mental nerve, (2) the lingual nerve, and (3) the infraorbital nerve. When the inferior alveolar-mental nerve is injured, the usual causes are the following:

1. Mandibular (body) fractures
2. Preprosthetic surgical procedures
3. Sagittal split osteotomy surgery
4. Mandibular resection for oral neoplasms
5. Removal of impacted lower third molars

Lingual nerve damage occurs in the course of surgery to remove oral malignancies or impacted third molars. Injury to the infraorbital nerve is most common during zygomaticomaxillary complex fractures.

Classification. Research and clinical experience have shown that surgical intervention to repair damaged

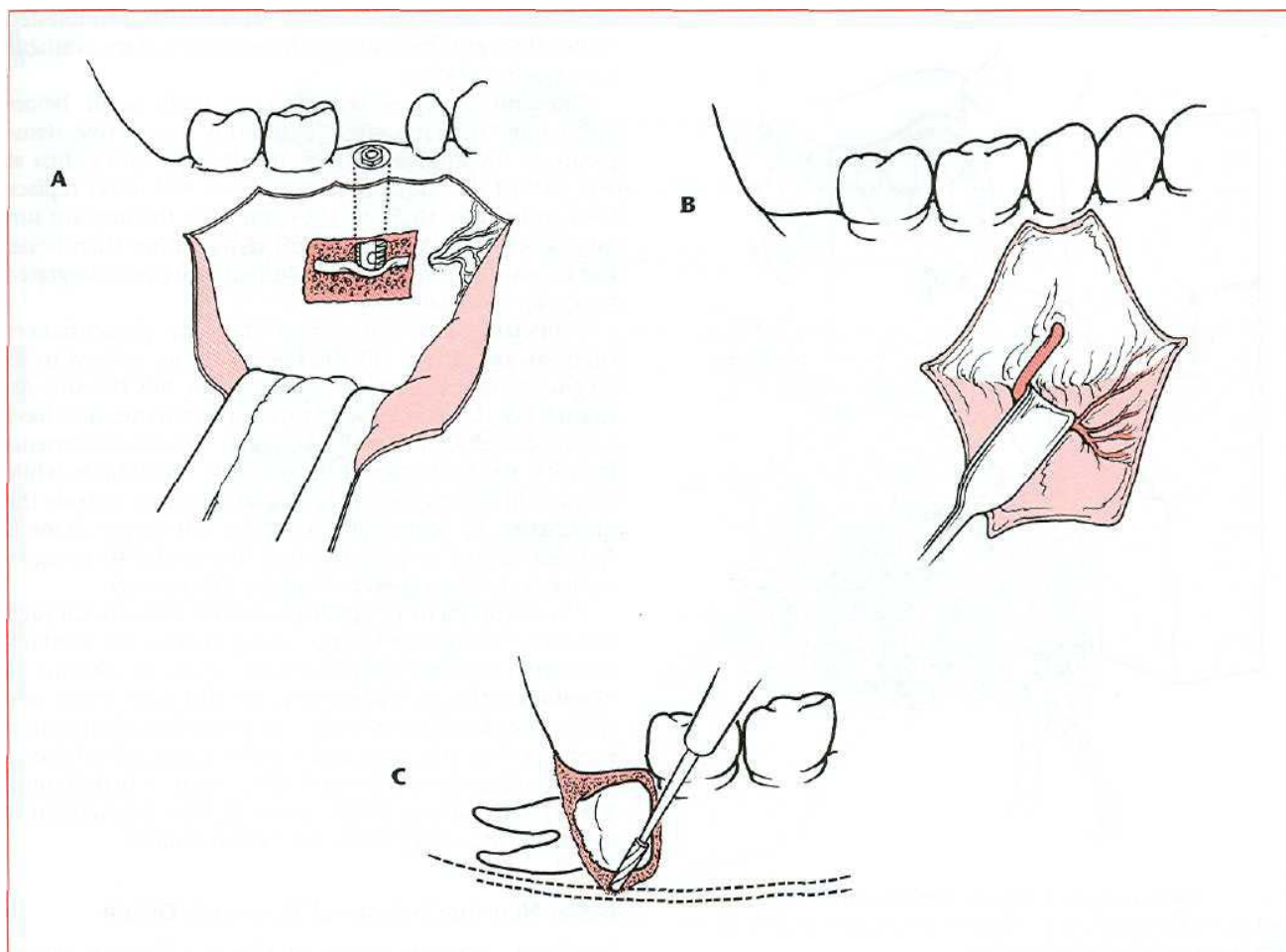

FIG. 4-10 Three types of peripheral nerve injury. A, Neurapraxia. Injury to nerve causes no loss of continuity of axon or endoneurium. Example shown is implant placed in inferior alveolar canal, compressing the nerve. B, Axonotmesis. Injury to nerve causes loss of axonal continuity but preserves endoneurium. Example shown is overly aggressive retraction of mental nerve. C, Neurotmesis. Injury to nerve causes loss of both axonal and endoneurium continuity. Example is cutting of inferior alveolar nerve during removal of deeply impacted third molar.

nerves is more successful when performed soon after the injury has occurred. Thus an understanding of the various types of nerve damage, especially their prognoses, is important because it enables the clinician to decide when referral for peripheral nerve surgery is warranted.

The three types of nerve injuries are (1) neurapraxia, (2) axonotmesis, and (3) neurotmesis (Fig. 4-10). Although a determination as to which type of nerve damage has occurred is usually made retrospectively, knowledge of the pathophysiology of each type is important for gaining an appreciation of nerve healing.

Neurapraxia, the least severe form of peripheral nerve injury, is a contusion of a nerve in which continuity of both the epineurial sheath and the axons is maintained. Blunt trauma or traction (i.e., stretching) of a nerve, inflammation around a nerve, or local ischemia of a nerve can produce a neurapraxia. Because there has been

no loss in axonal continuity, spontaneous full recovery of nerve function usually occurs in a few days or weeks.

Axonotmesis has occurred when the continuity of the axons but not the epineurial sheath is disrupted. Severe blunt trauma, nerve crushing, or extreme traction of a nerve can produce this type of injury. Because the epineurial sheath is still intact, axonal regeneration can (but does not always) occur with a resolution of nerve dysfunction in 2 to 6 months.

Neurotmesis, the most severe type of nerve injury, involves a complete loss of nerve continuity. This form of damage can be produced by badly displaced fractures, severance by bullets or knives during an assault, or by iatrogenic transection. Prognosis for spontaneous recovery of nerves that have undergone neurotmesis is poor, except if the ends of the affected nerve have been left in close approximation and properly oriented.

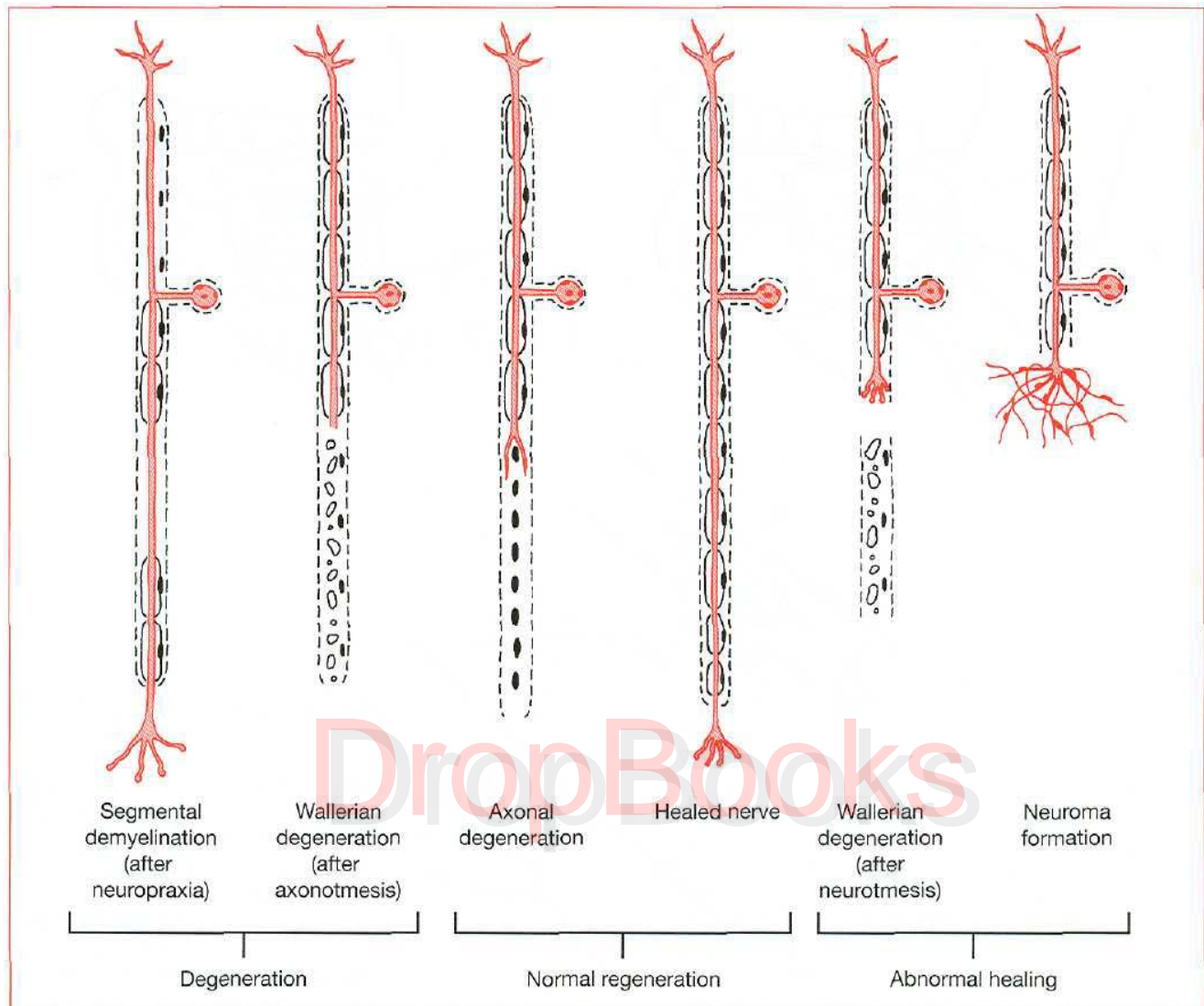

FIG. 4-11 Diagram of normal and abnormal peripheral nerve response to injury.

Nerve healing. Nerve healing usually has two phases: (1) degeneration and (2) regeneration. Two types of degeneration can occur. The first is segmental demyelination, in which the myelin sheath is dissolved in isolated segments. This partial demyelination causes a slowing of conduction velocity and may prevent the transmission of some nerve impulses. Symptoms include paresthesia (a spontaneous and subjective altered sensation that a patient does not find painful), dysesthesia (a spontaneous and subjective altered sensation that a patient finds painful), hyperesthesia (excessive sensitivity of a nerve to stimulation), and hypesthesia (decreased sensitivity of a nerve to stimulation). Segmental demyelination can occur after neurapraxic injuries or with vascular or connective tissue disorders (Fig. 4-11).

Wallerian degeneration is the second type of degeneration occurring after nerve trauma. In this process the

axons and myelin sheath of the nerve distal to the site of nerve trunk interruption* (away from the central nervous system) undergo disintegration in their entirety. The axons proximal to the site of injury (toward the central nervous system) also undergo some degeneration, occasionally all the way to the cell body but generally just for a few nodes of Ranvier. Wallerian degeneration stops all nerve conduction distal to the proximal axonal stump. This type of degeneration follows nerve transection and other destructive processes that affect peripheral nerves (see Fig. 4-11).

*The terms *axial* and *proximal* used in the description of nerves and bones refer to positions farthest away from (i.e., distal) or nearest to (i.e., proximal) the central nervous system. In this case, distal is not used in the same sense as is common when referring to teeth and the dental arch.

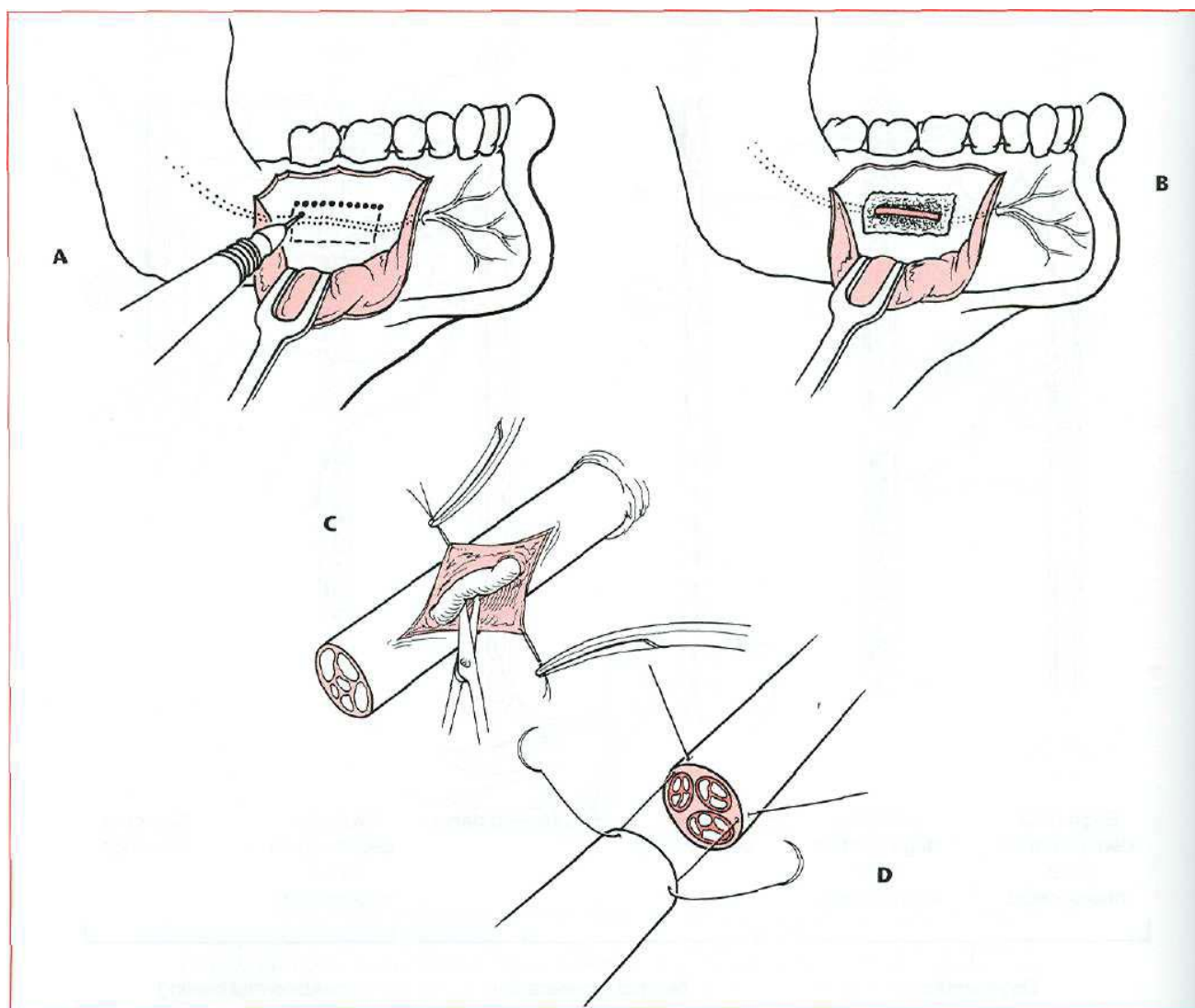

FIG. 4-12 A, Example of intraoral approach to inferior alveolar nerve for microneurosurgery. Area over portion of nerve to be exposed is scored to allow the overlying bone to be removed. B, Exposed nerve ready for surgical repair. C, Opening of nerve trunk to expose fascicles. In this illustration an individual fascicle is being dissected away from the others as part of a decompression procedure. D, Epineurial repair of sectioned nerve trunk. Sutures are being placed to reestablish continuity of epineurium.

Regeneration of a peripheral nerve can begin almost immediately after nerve injury. Normally the proximal nerve stump sends out a group of new fibers (the growth cone) that grow down the remnant Schwann cell tube. Growth progresses at a rate of 1 to 1.5 mm per day and continues until the site innervated by the nerve is reached or growth is blocked by fibrous connective tissue or bone. During regeneration new myelin sheaths may form as the axons increase in diameter. As functional contacts are made, the patient will experience altered sensations in the previously anesthetic area, which take the form of paresthesias or dysesthesias.

Problems can occur during regeneration that prevent normal nerve healing. If the continuity of the Schwann cell tube is disrupted, connective tissue may enter the tube while it is partially vacant. When the growth cone

reaches the connective tissue obstruction, it may find a way around it and continue on, or it may form a mass of aimless nerve fibers that constitutes a traumatic *neuroma* subject to pain production when disturbed (Fig. 4-12).

BIBLIOGRAPHY

- Cohen IK, Diegelmann RF, Lindblad WJ: *Wound healing—biological and clinical aspects*, Philadelphia, 1992, WB Saunders.
- James RA, McKinney RV Jr, Meffert RM: Tissues surrounding dental implants. In Misch CE, editor: *Contemporary implant dentistry*, St Louis, 1999, Mosby.
- Leaper DJ, Harding KG: *Wounds—biology and management*, Oxford, 1998, Oxford University Press.
- Wong EKM: The biology of alveolar healing following the removal of impacted teeth. In Ailing C, Helfrick J, Ailing R, editors: *Impacted teeth*, Philadelphia, 1993, WB Saunders.